

Case Report

Accessory renal artery on the right side- A case report

Dr Poorwa Baburao Kardile^{1*}, Dr Jaideo Manohar Ughade², Dr Sanobar I. Shaikh³

¹Assistant Professor, ²Associate Professor, ³Professor and Head, Department of Anatomy, Shri Vasantnao Naik Government Medical College, Yavatmal 445001, Maharashtra.

***Corresponding author**

Dr Poorwa Baburao Kardile

Email: drpoorwakardile@yahoo.com

Abstract: During routine anatomy dissection of first year MBBS student, we observed accessory renal artery in 60 year old embalmed female cadaver. The superior renal artery had course of normal renal artery while the inferior renal artery which is called as accessory renal artery arose from anterior aspect of abdominal aorta, below superior mesenteric artery. Microvascular technique is employed during renal transplant surgery. Knowledge of such accessory artery is essential for the safe prognosis of renal transplant surgeries.

Keywords: female cadaver, renal artery, accessory renal artery.

INTRODUCTION

Normally a single renal artery arises from lateral aspect of abdominal aorta and supplies the kidney of respective side. Various terms have been used for an additional artery supplying kidney like accessory, supernumerary, aberrant, supplementary. Accessory renal artery may enter into the hilum or reach the pole of each kidney. Accessory renal artery commonly arises from abdominal aorta[1-2]. It may rarely arise from superior mesenteric, inferior mesenteric, common iliac artery[3-5]. Knowledge of variations in the renal artery is important during renal transplants, vascular reconstructions, while performing radiological techniques, during nephrectomy and surgical resection[6,7].

CASE REPORT

During routine gross anatomy dissection of 60 years old embalmed female cadaver we observed accessory renal artery on the right side. The right kidney received superior and inferior renal arteries. Both these arteries originated from abdominal aorta, both of them entered the hilum of right kidney and were 3 cm apart from each other(Fig 1).

The superior renal artery arose from lateral aspect of abdominal aorta just below the origin of superior mesenteric artery. This artery reached the hilum of the kidney by passing behind the inferior vena cava and the right renal vein. The accessory inferior renal artery originated from anterior aspect of abdominal aorta 3 cm below the superior renal artery. The inferior renal artery reached the hilum of the kidney by passing anterior to the inferior vena cava and below the renal vein(Fig 2).



Fig-1: Showing origin of both arteries from abdominal aorta.



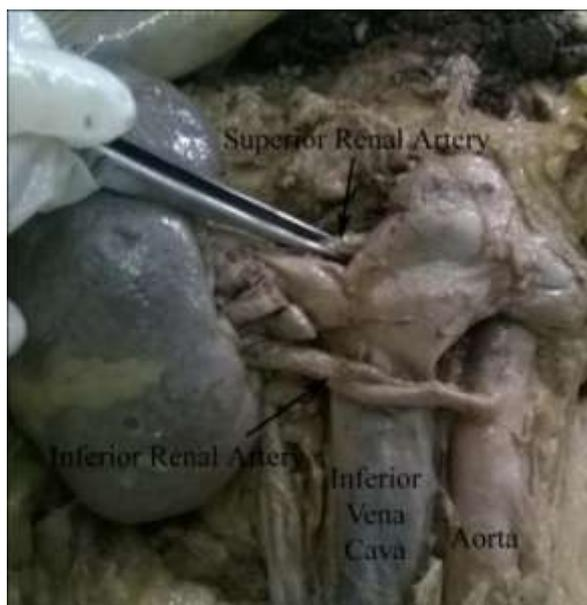

Fig-2: Both superior and inferior renal arteries entering hilum and there relation to inferior vena cava.

DISCUSSION

Accessory renal arteries commonly arise from abdominal aorta. Occasionally a single trunk may derive from abdominal aorta which further bifurcate into two branches as reported by Levine[8]. The accessory renal artery may arise from other sources like common iliac artery, superior and inferior mesenteric artery[3,9]. The reason for such variation can be explained by the embryological development of renal vessels. There can be defect in the fusion of dorsal and ventral vessels which appear in distribution of these vessels at the hilum. Merklin and Michels classified supernumerary renal arteries depending upon their origin[10]. Felix has given embryological explanation to this variation. In an 18mm fetus, the developing mesonephros, metanephros, suprarenal glands, gonads are supplied by nine pairs of lateral mesonephric arteries arising from the dorsal aorta. Felix divided these arteries into three groups as follows: 1st and 2nd arteries as cranial, 3rd to 5th as middle and 6th to 9th arteries as caudal group[11]. The middle group gives rise to renal arteries. Persistence of more than one group of artery of the middle group results in multiple renal arteries. Thus the accessory renal artery in our case is due to persistence of lateral mesonephric arteries from the middle group.

CONCLUSION

The knowledge of supernumerary renal arteries is essential before performing transplantation surgeries where microvascular techniques are employed to reconstruct the renal arteries. Transplanting a kidney with accessory renal arteries has several disadvantages like acute tubular necrosis, rejection episodes and decreased graft function. Knowledge of variations in the renal artery is important during renal transplants, vascular reconstructions, while performing radiological techniques, during nephrectomy and surgical resection.

REFERENCES

1. Harvey RW; A case of multiple renal arteries. *Anat Rec*, 1914; 6 (8): 333-339
2. Nayak BS; Multiple variations of right renal vessels. *Singapore Med J*, 2008; 49 (6): 153-155.
3. Lacout A, Thariate J, Marcy PY; Main right renal artery originating from the superior mesenteric artery. *Clin Anat*, 2012 Nov; 25 (8) :977-8.
4. Gesase AP; Rare origin of supernumerary renal vessels supplying the lower pole of the left kidney. *Ann Anat*, 2007; 189 (1):53-8
5. Asala SA, Asumbuko-Kahamba NM, Bidmos MA; An unusual origin of supernumerary renal arteries:case report. *East Afr Med J*, 2001; 78 (2):686-7
6. Olsson O, Wholey M; Vascular abnormalities in gross anomalies of kidneys. *Acta Radiologica*, 1964; 2:420-432.
7. Nathan H, Glezer I; Right and left accessory renal arteries arising from a common trunk associated with unrotated kidneys. *Journal of Urology*, 1984; 132 (1):7-9.
8. Levine ND; An unusual renal arterial anomaly: common origin of arteries to the lower poles. *Br J Radiol*, 1970; 43 (505):66-67.
9. Pestemalci T, Mavi A, Yeldiz YZ, Yildirim M, Gumusburun E; Bilateral triple renal arteries. *Saudi J Kidney Dis Transplant*, 2009; 20:468-70.
10. Merklin RJ, Michels NA; The variant renal and suprarenal blood supply with data on the inferior phrenic, ureteral and gonadal arteries; a statistical analysis based on 185 dissections and review of literature. *The Journal of the International College of Surgeons*, 1958; 29(1):41-76.
11. Felix W; Mesonephric arteries (aa mesonephrica). In *Manual of Human Embryology*, Keibel F, Mall FP editors, Lippincott, Philadelphia, Pa, USA, 1912, 22: 820-825.